

Wednesday, January 25, 12

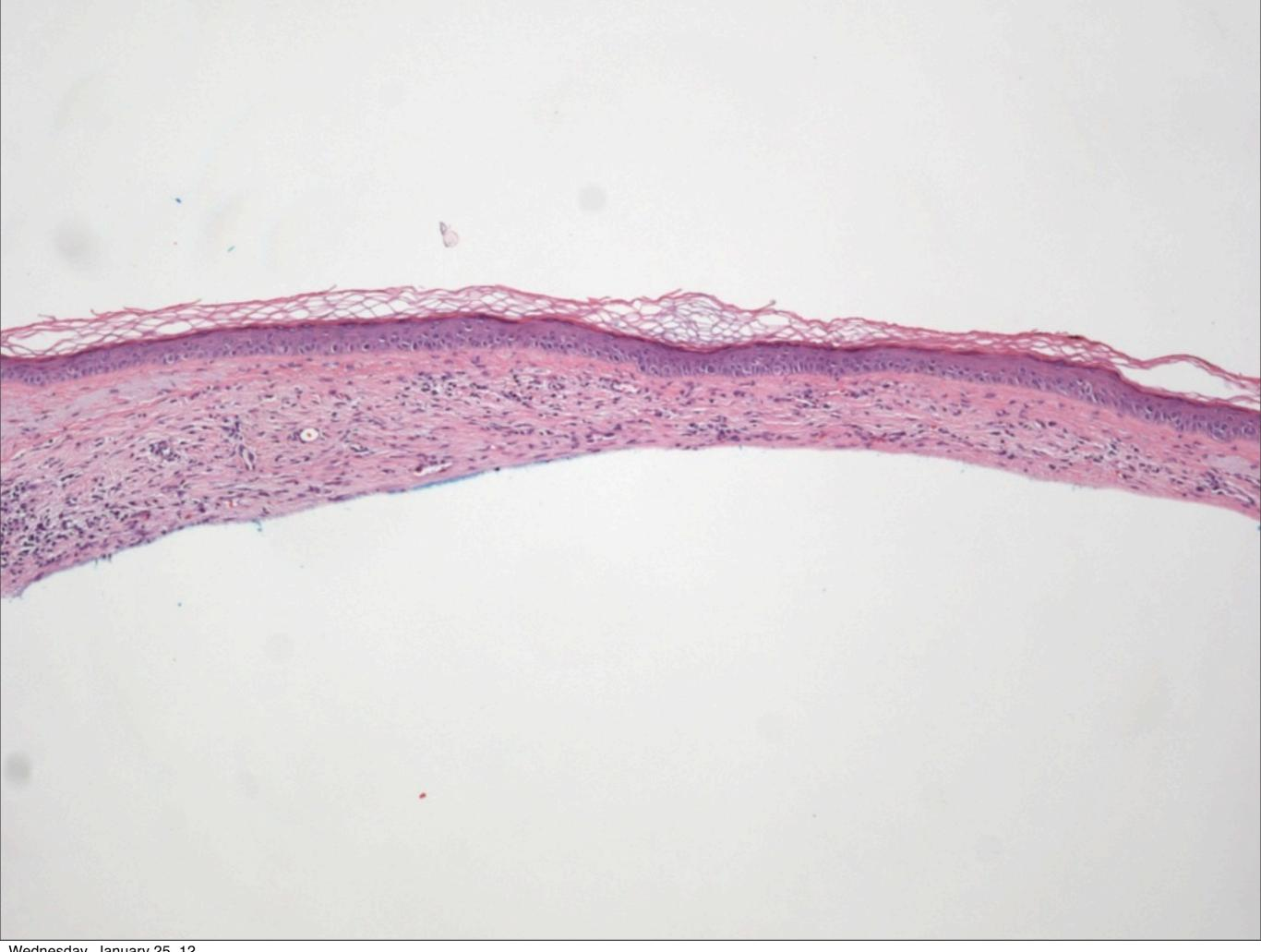

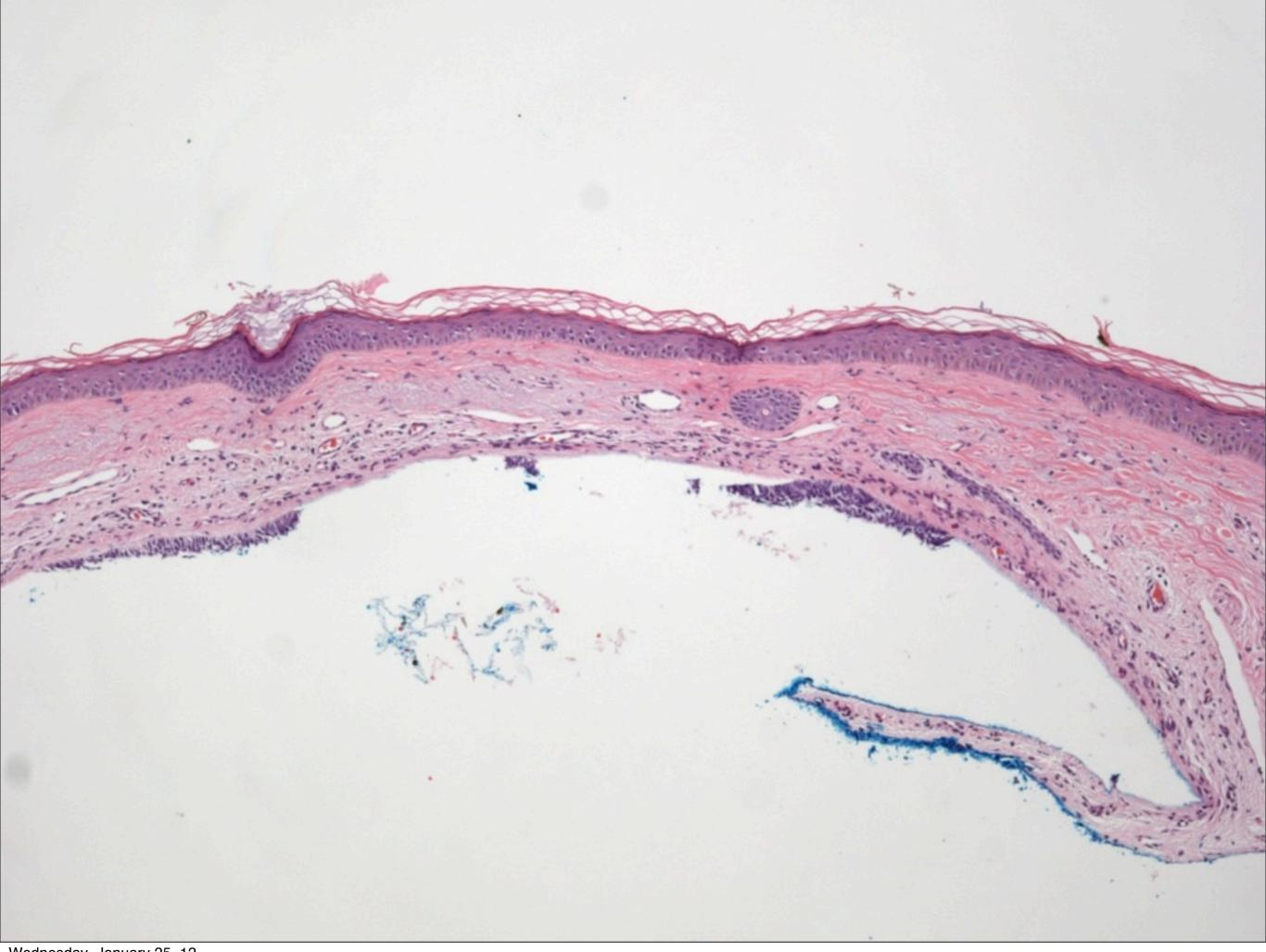

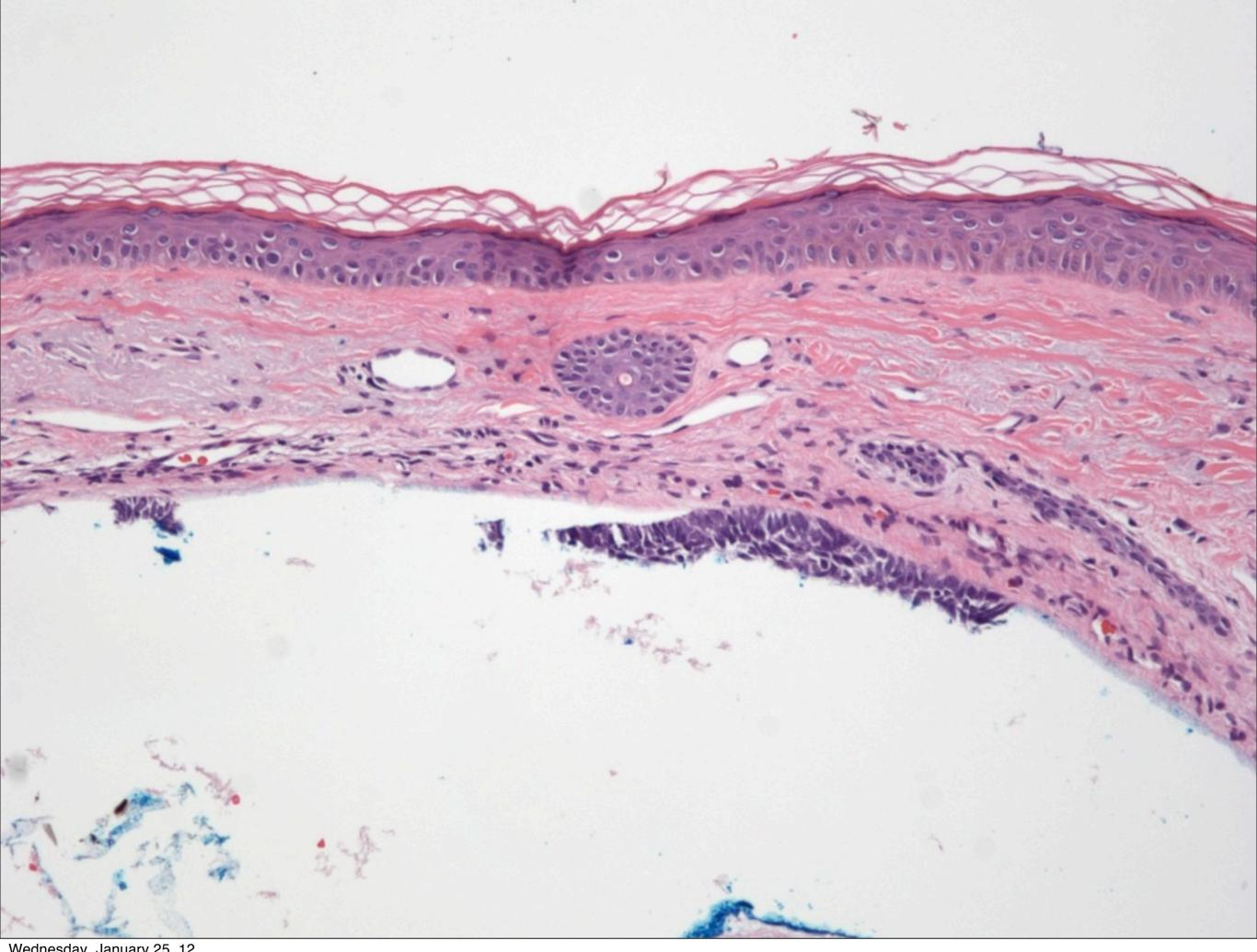

Wednesday, January 25, 12

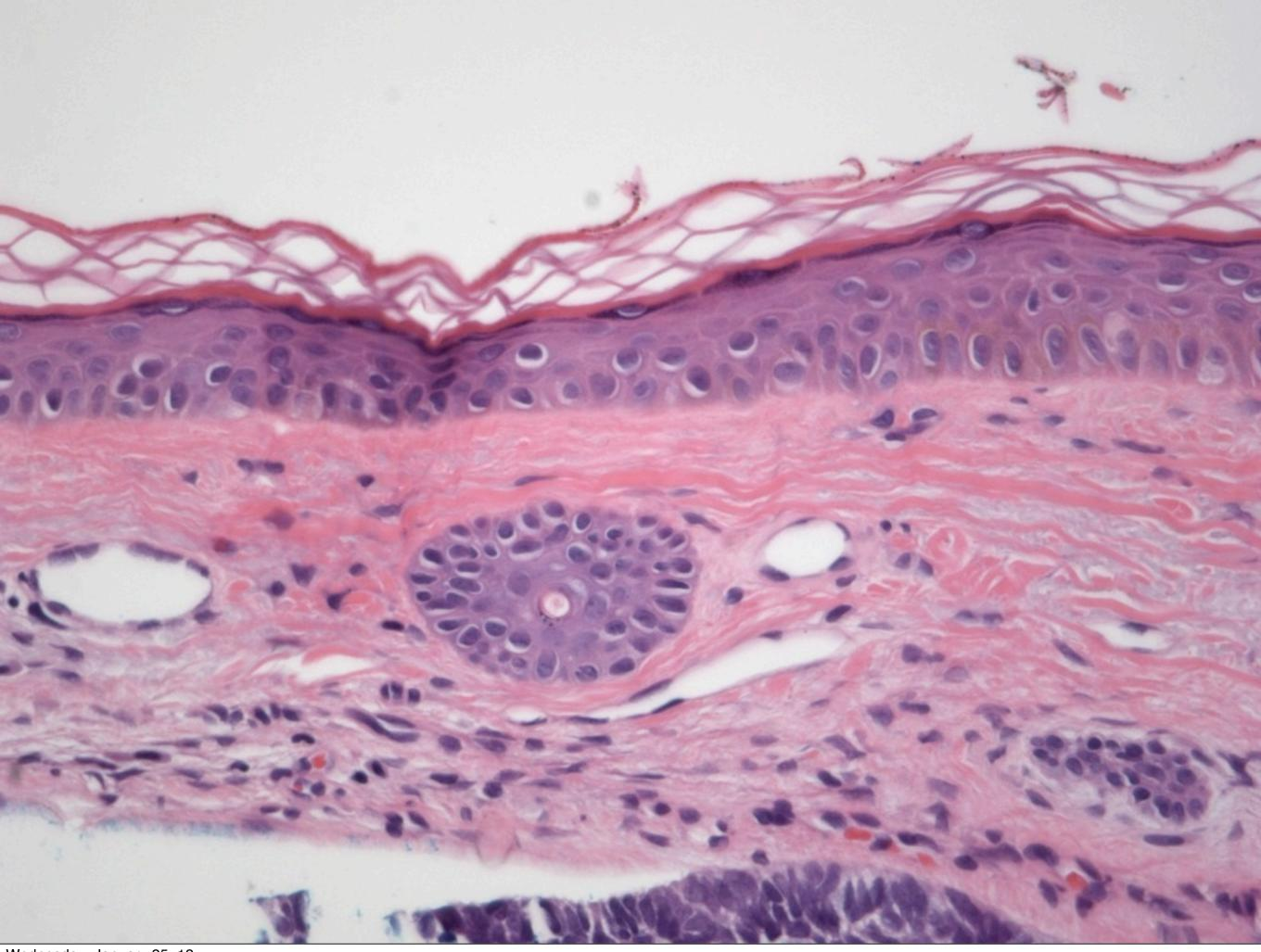

Wednesday, January 25, 12

## Nodular and Cystic Basal Cell Carcinoma

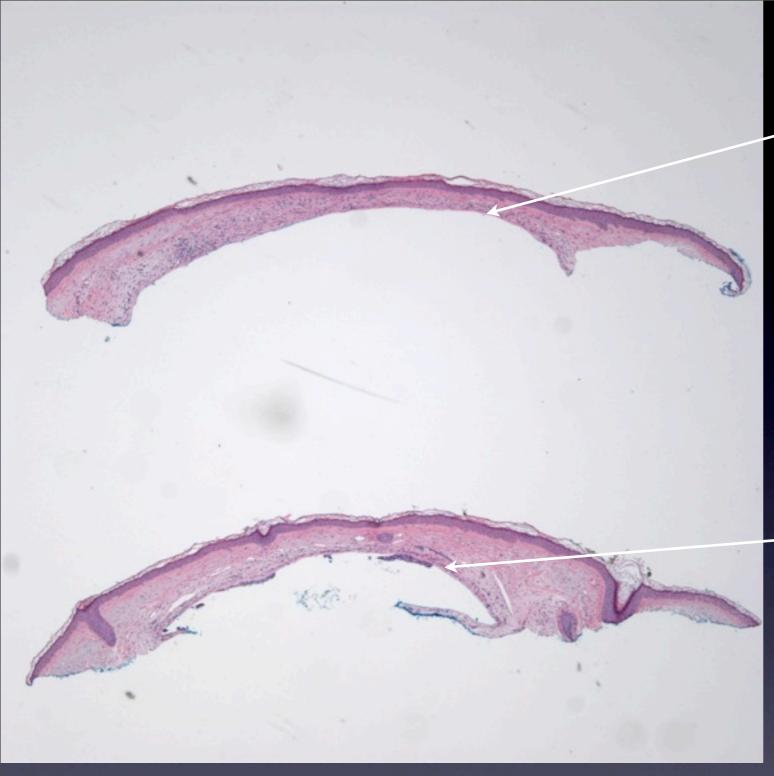

This variant of BCC may present with an empty cystic space

Important to cut deepers to see the basal cells clinging to the cavity